

Frontal

Orbicular
de los ojos

Zigomático

Buccinador

Orbicular
de la boca

Temporal

Occipital

Masetero

Esternocleidomastoideo

Trapezio

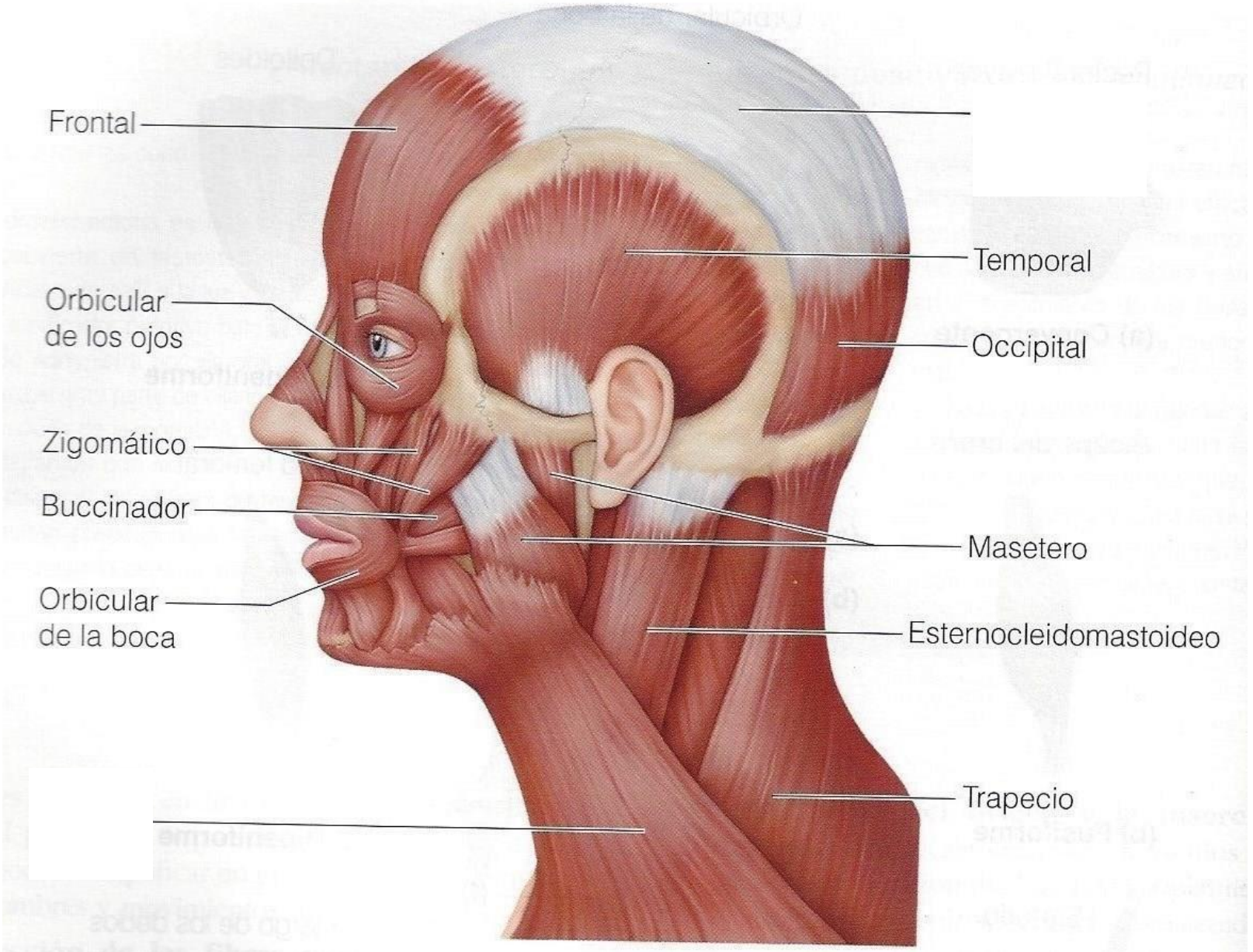

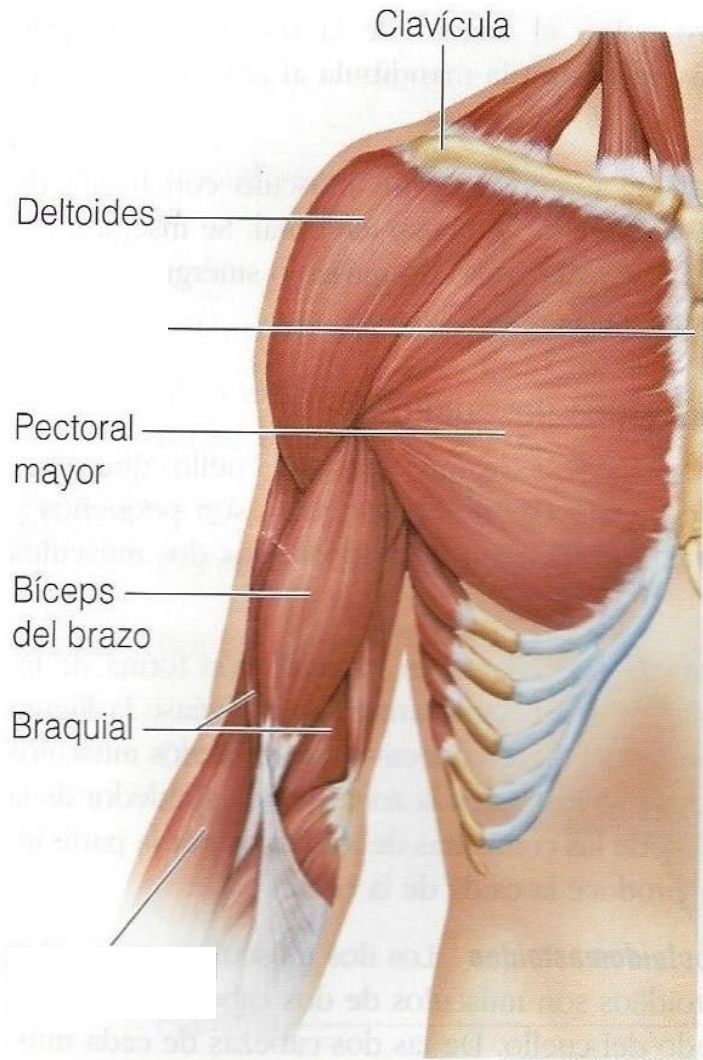

(a)



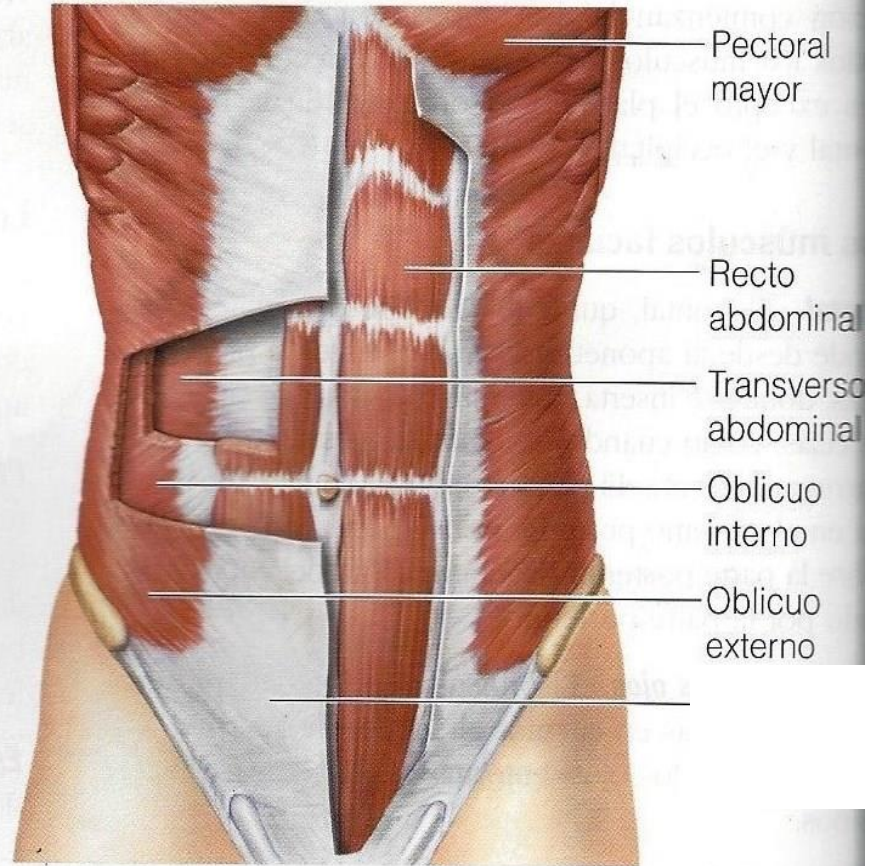

(b)





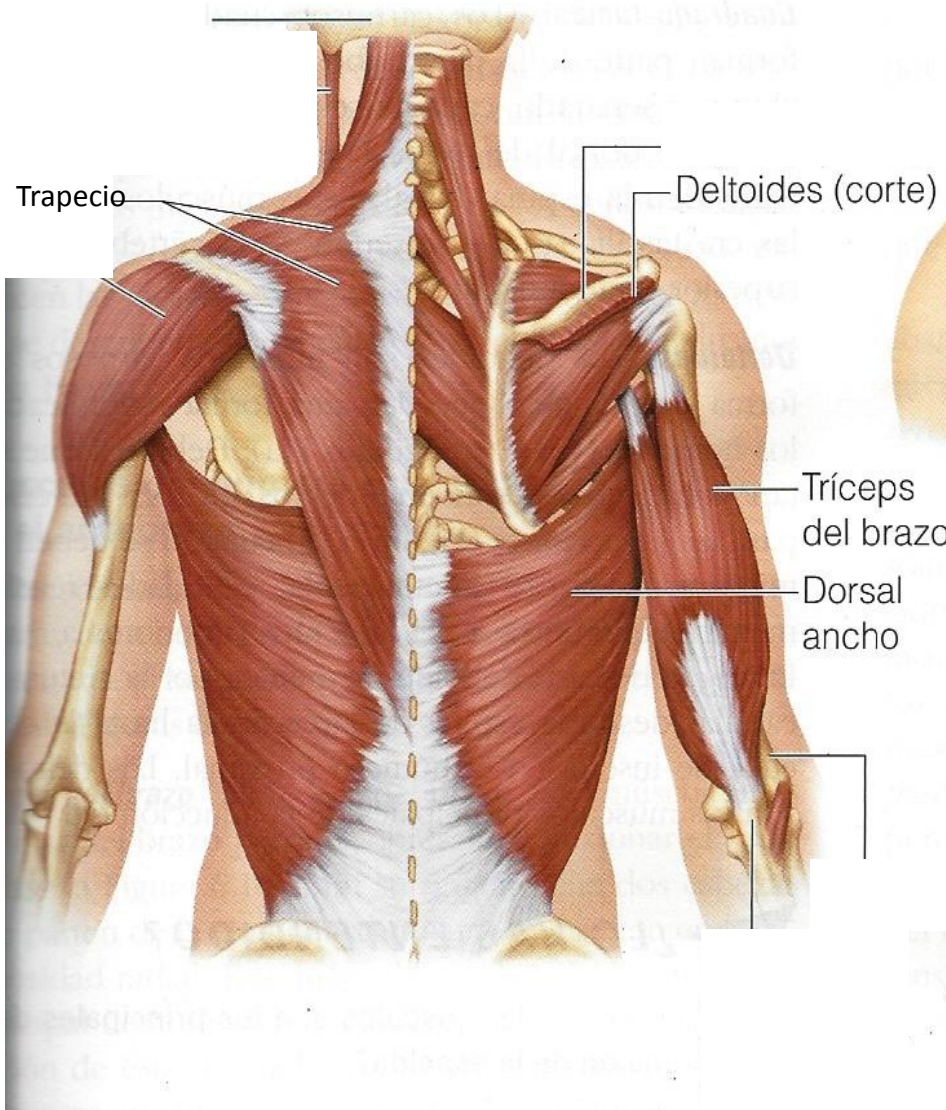

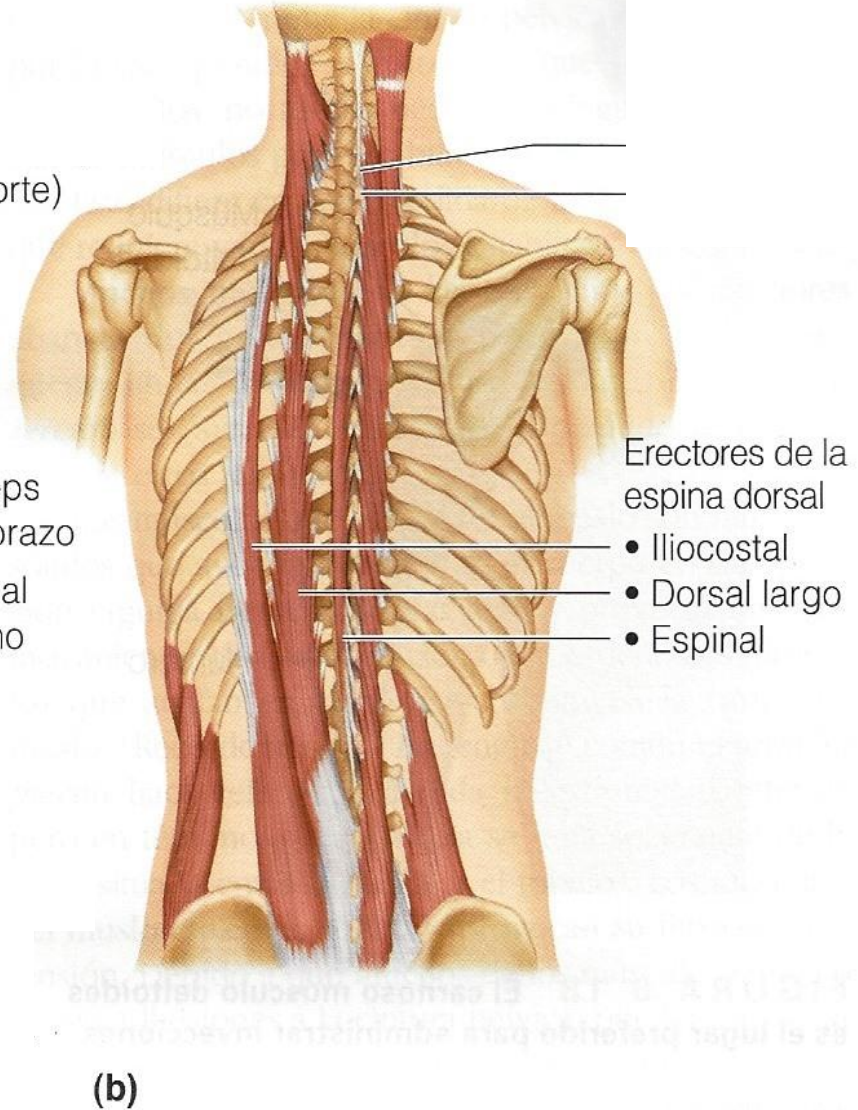

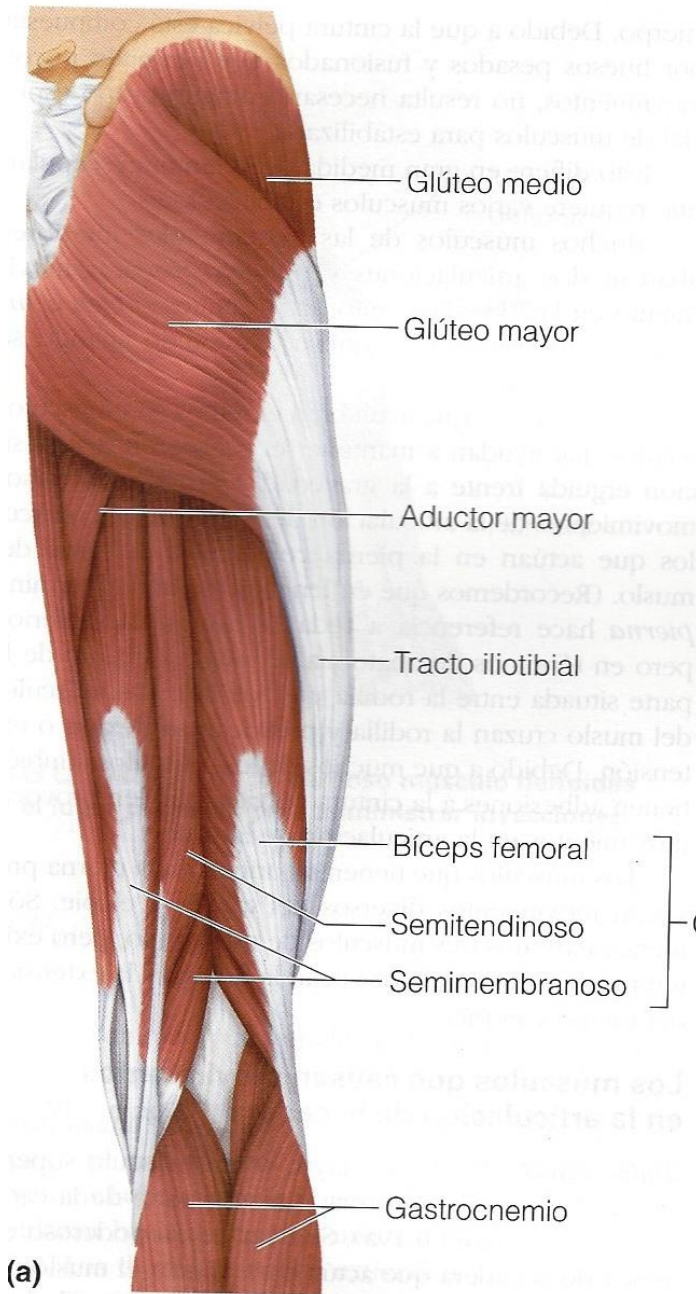

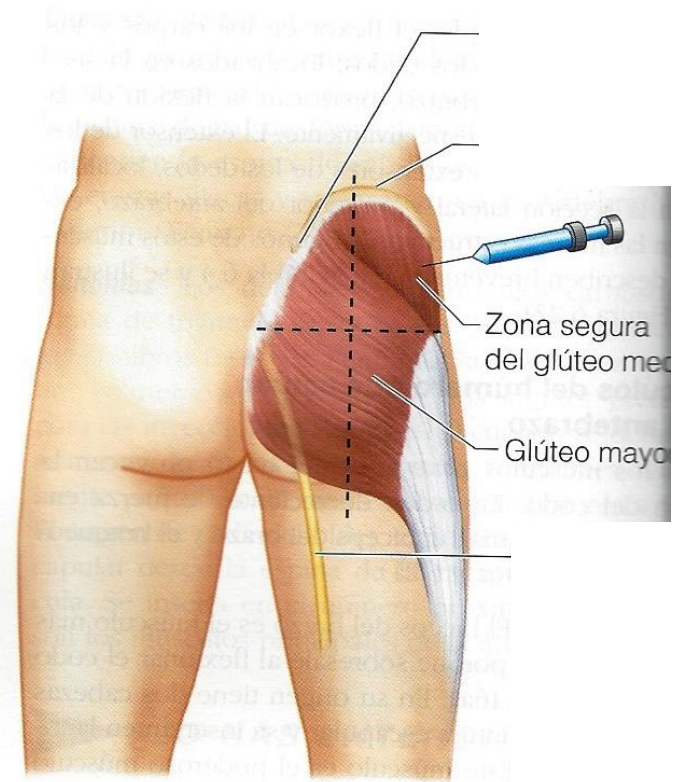

(b)

Grupo de músculos isquiotibiales

