CALVARIA

TEMPORAL BONES

PARIETAL BONES

parts of the single
frontal, sphenoid,
& occipital bones



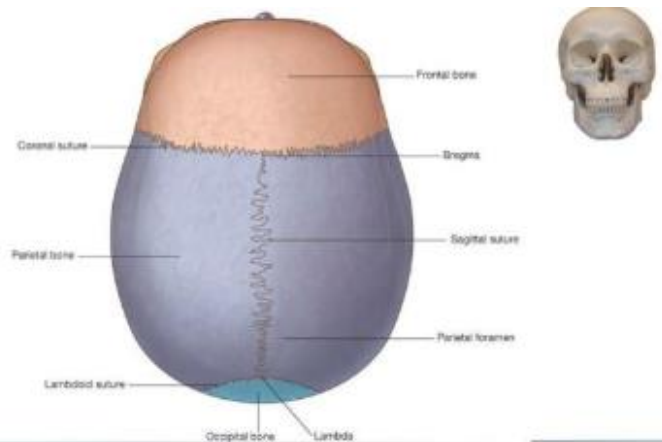

CRANIAL BASE

mainly parts of the

Sphenoid bone

Temporal bones

Occipital bone



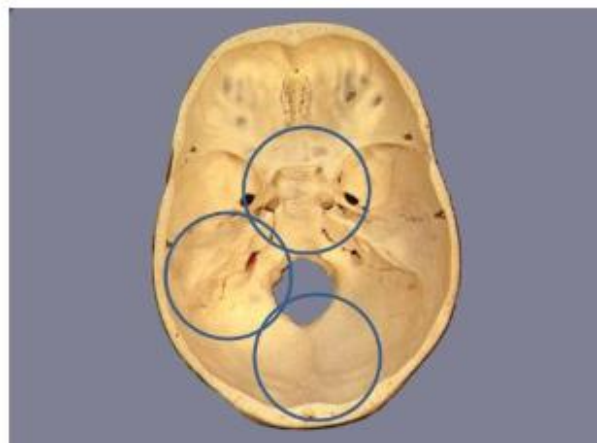

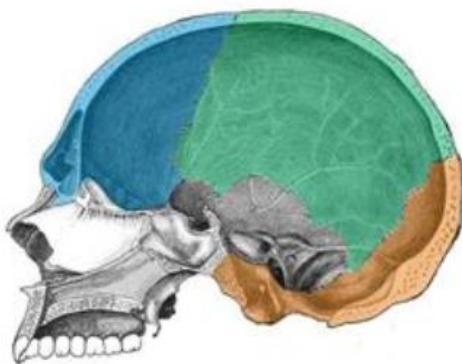

a) Bones of the calvarium



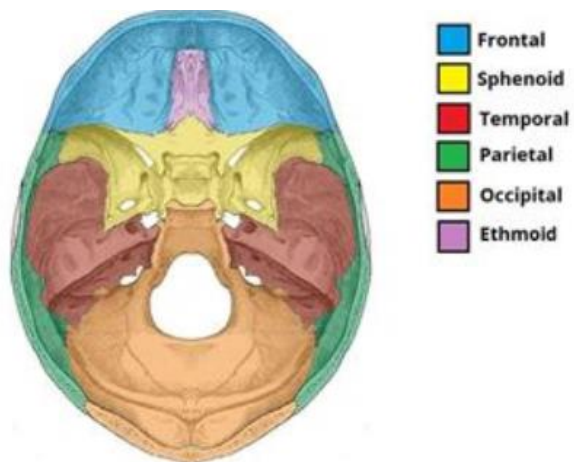

b) Bones of the cranial base